

Idiopathic Gingival Enlargement



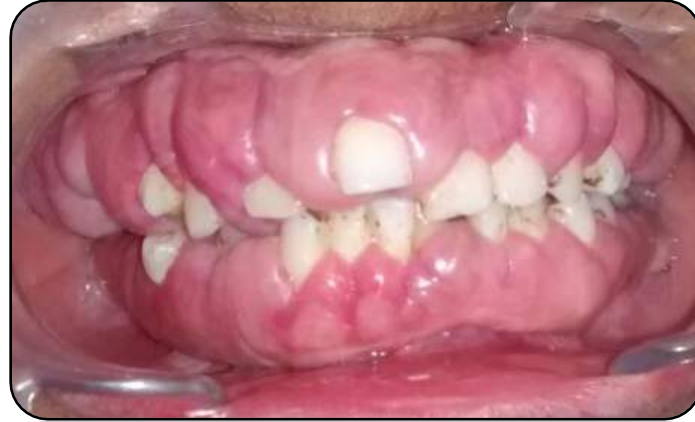

FRONTAL VIEW



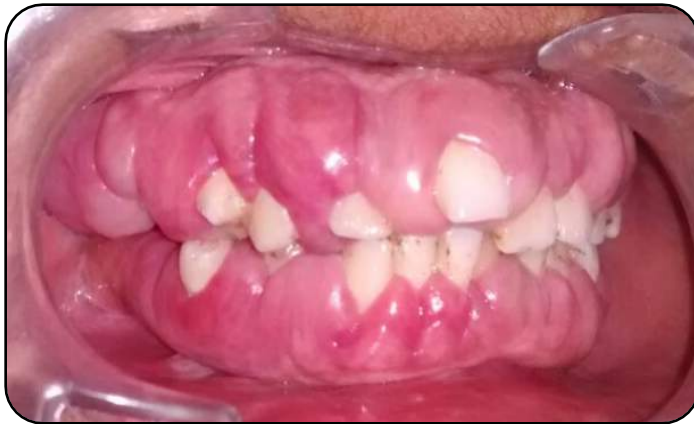

RIGHT LATERAL VIEW



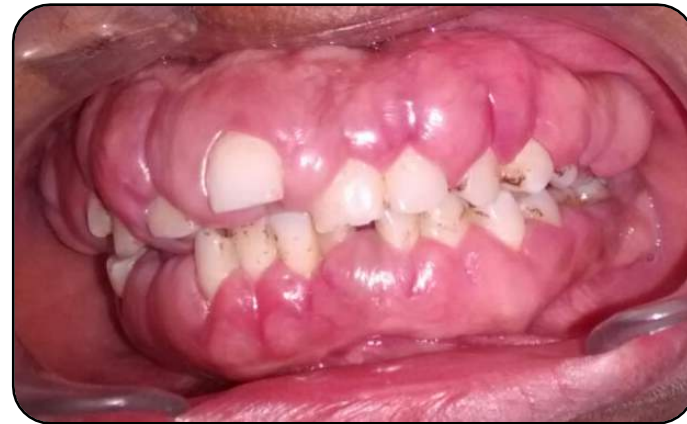

LEFT LATERAL VIEW



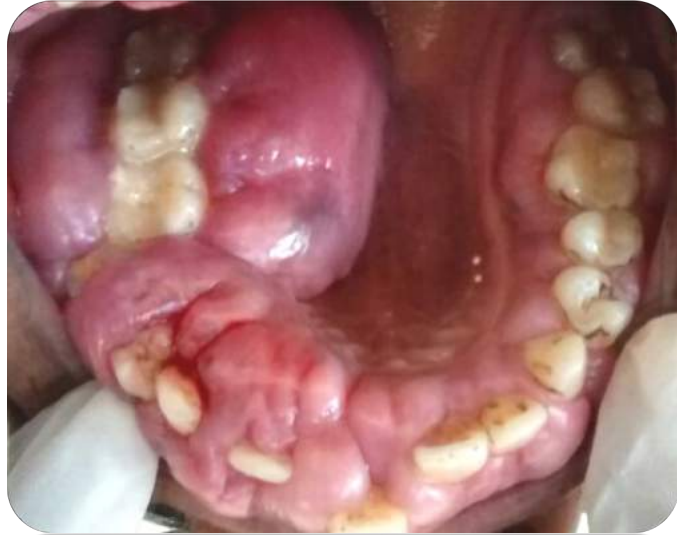

MAXILLARY OCCLUSAL VIEW

MANDIBULAR OCCLUSAL VIEW





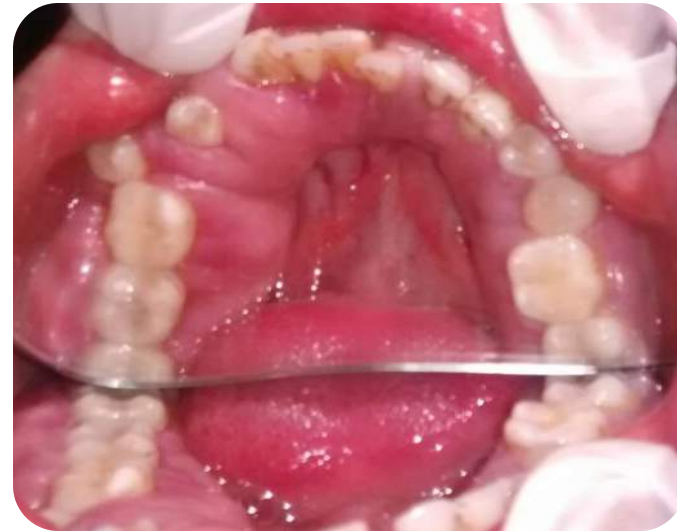

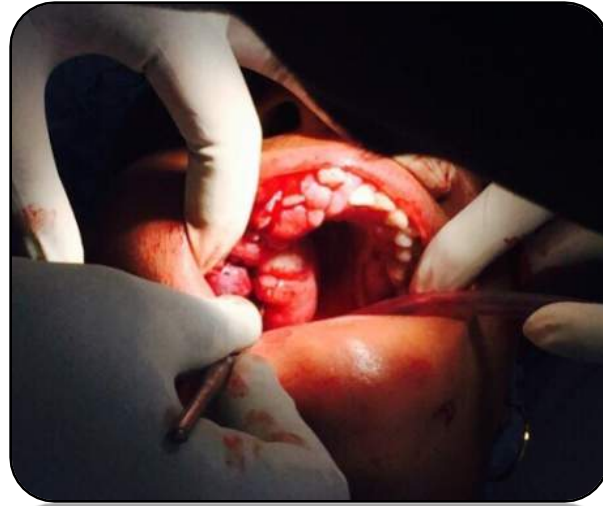

PRE – OPERATIVE VIEW



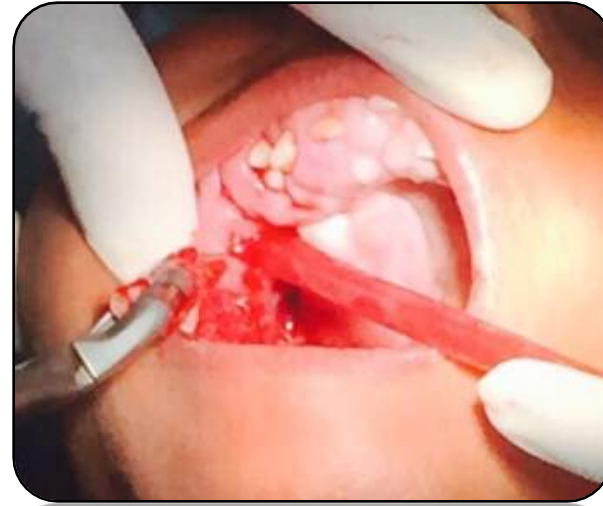

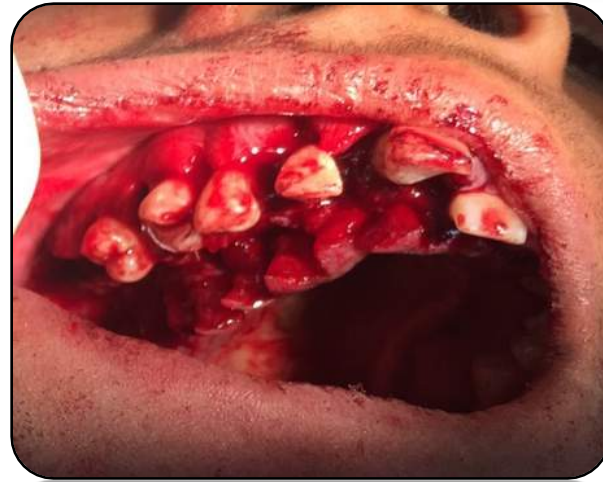

POST OPERATIVE – AFTER EXCISION



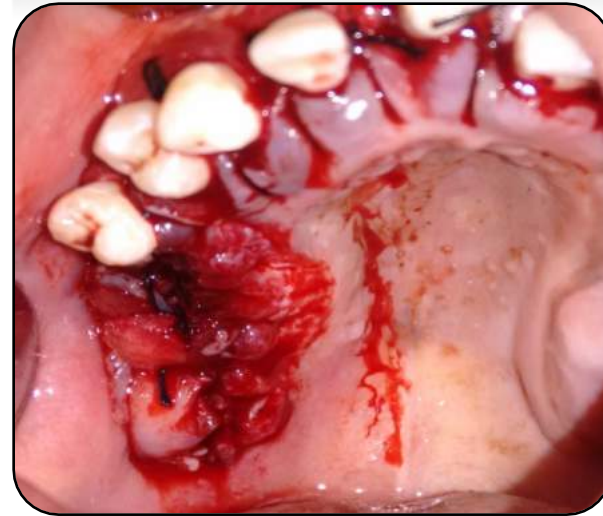

AFTER SUTURING



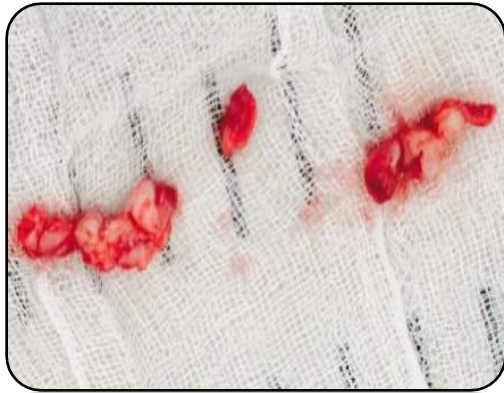

EXCISED TISSUE



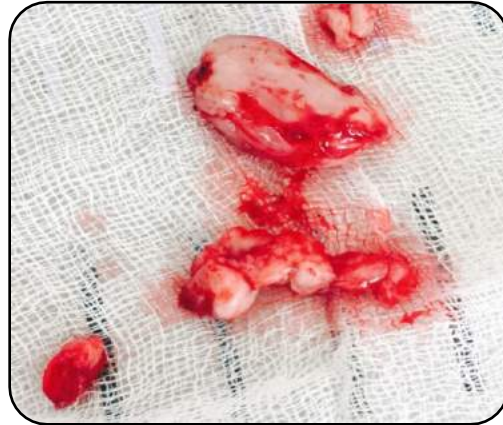

EXCISED TISSUE

EXTRACTED TEETH





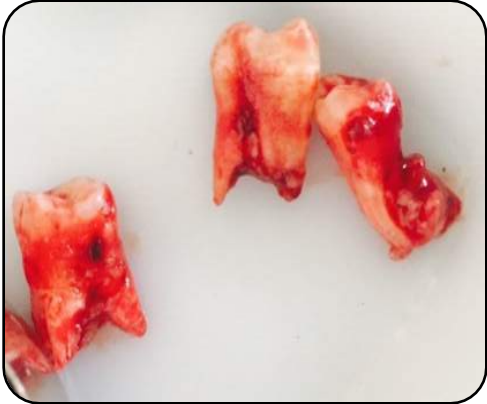

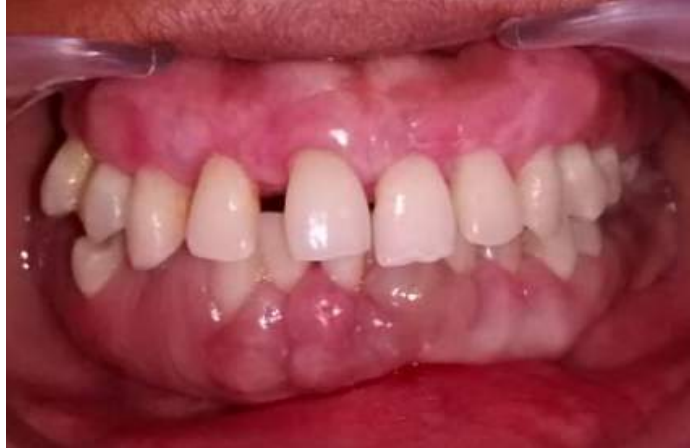

Post op- second quadrant



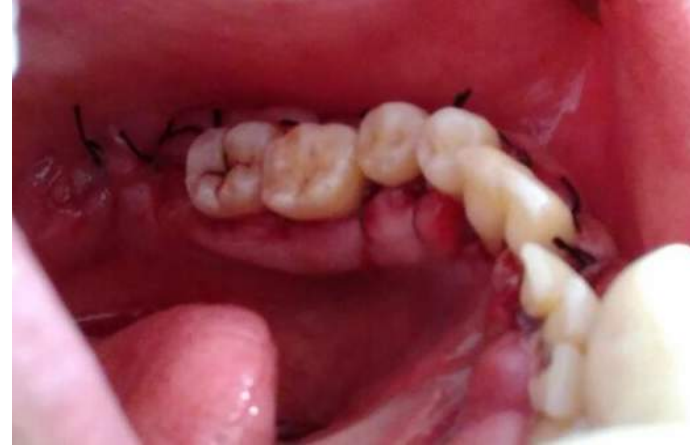

After suturing - third quadrant



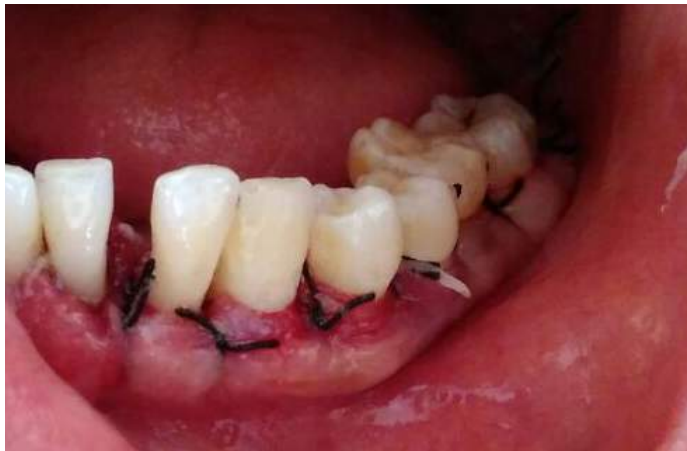

After suturing - third quadrant



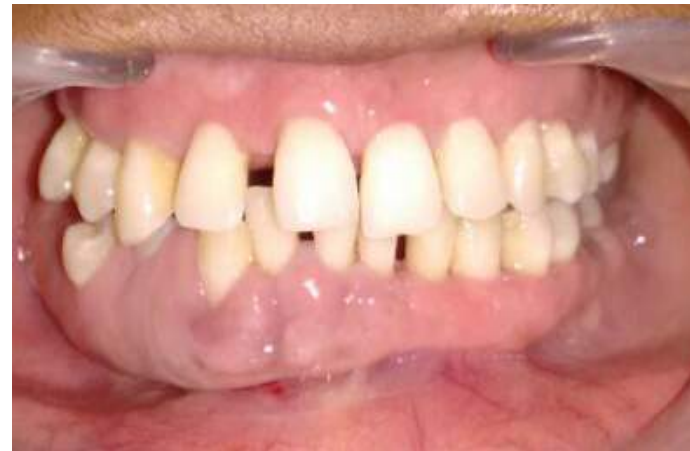

Post op- third quadrant



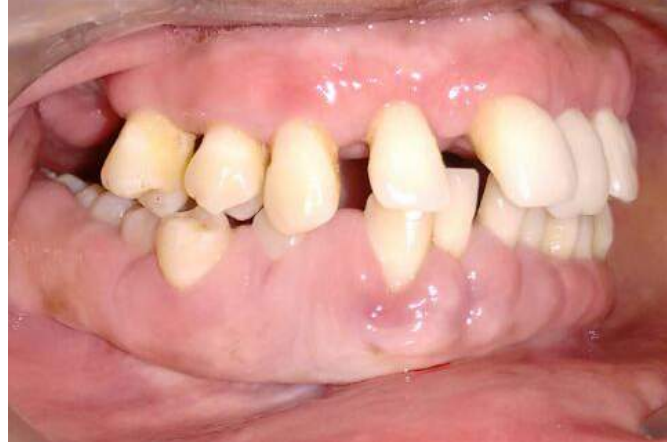

Pre- op fourth quadrant



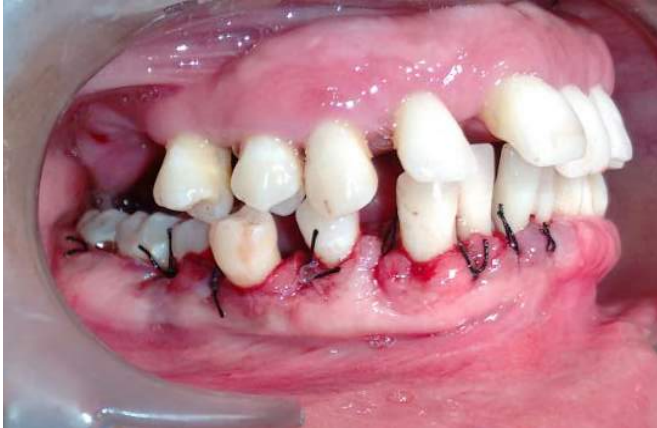

After suturing- fourth quadrant



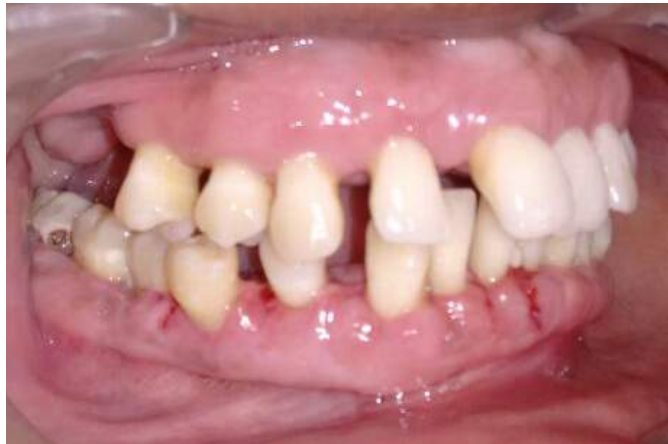

After suture removal - fourth quadrant



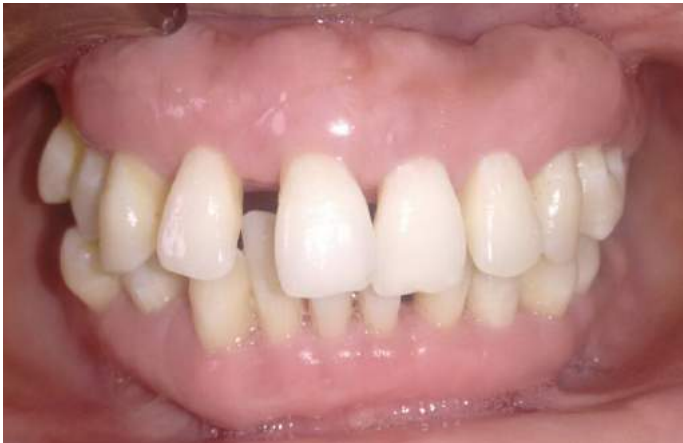

Post op one week



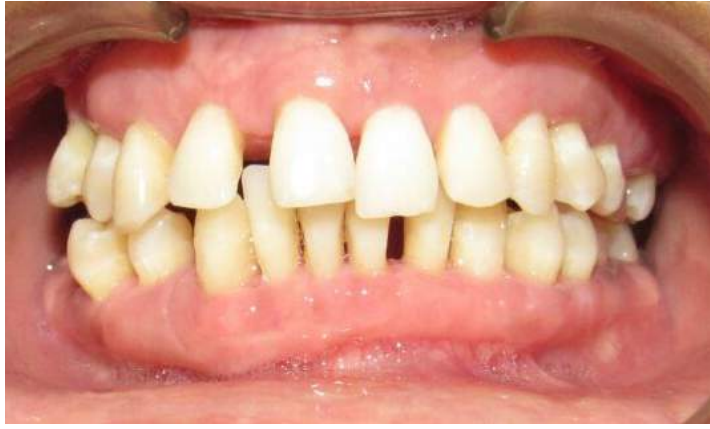

Post op – one month



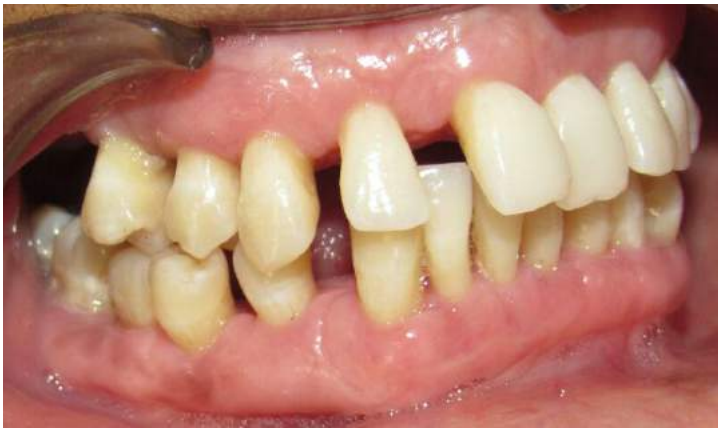

Post op – right lateral



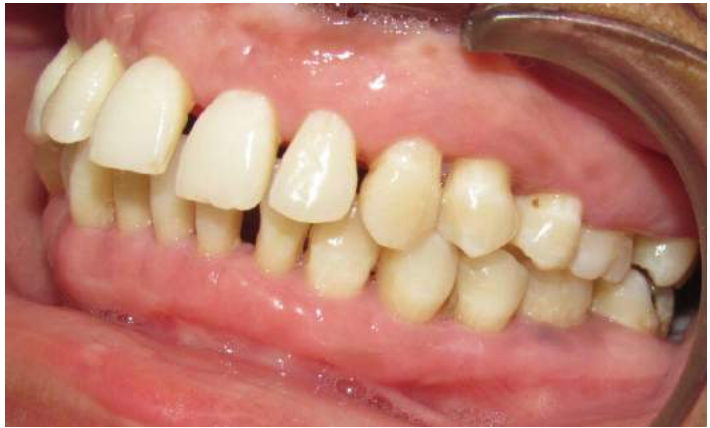

Post op – left lateral



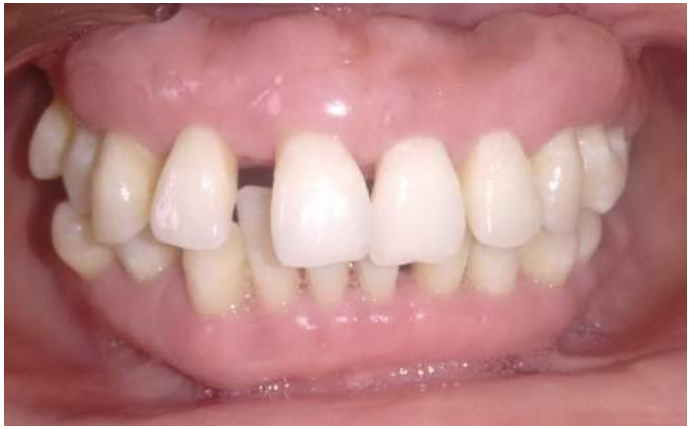

Post op two month



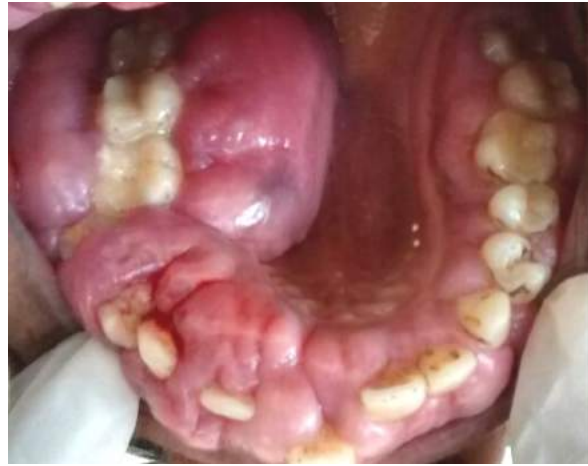

Pre operative



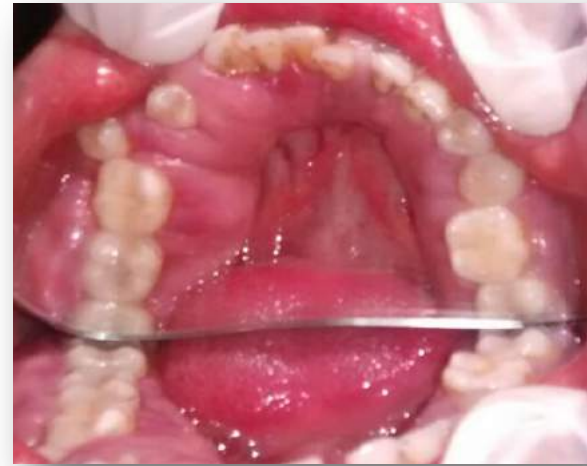

Pre operative



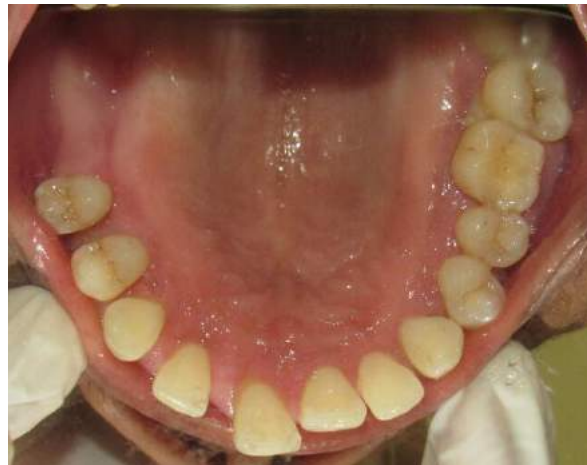

Postoperative



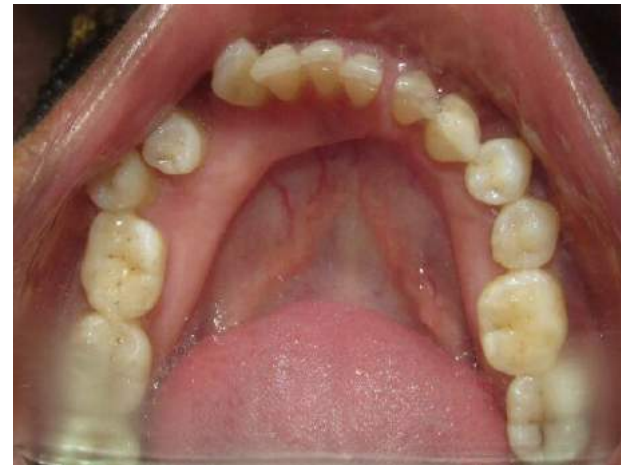

Postoperative

9 MONTHS FOLLOW UP



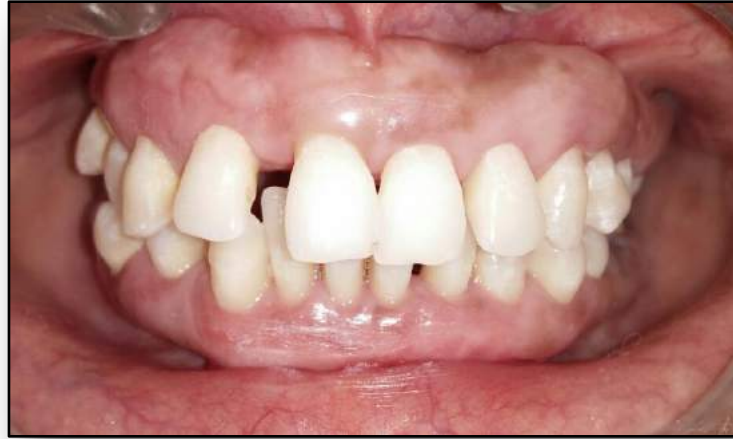

POST -OP, FRONTAL VIEW



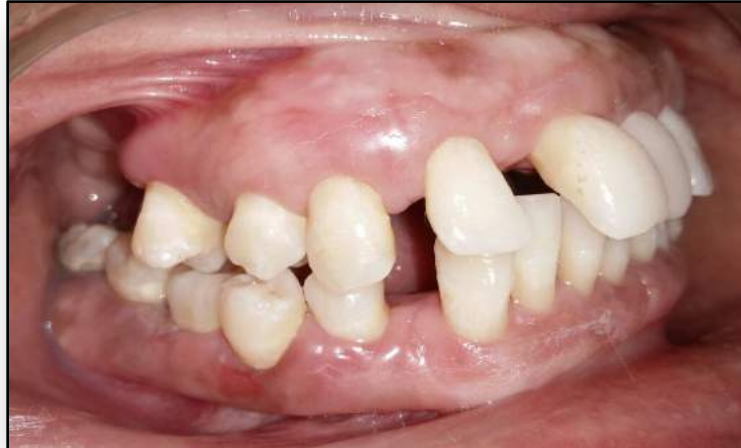

POST -OP, RIGHT LATERAL VIEW



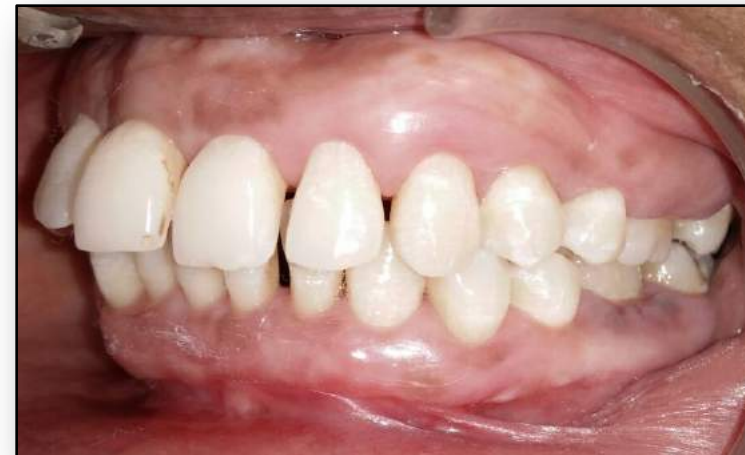

POST -OP, LEFT LATERAL VIEW



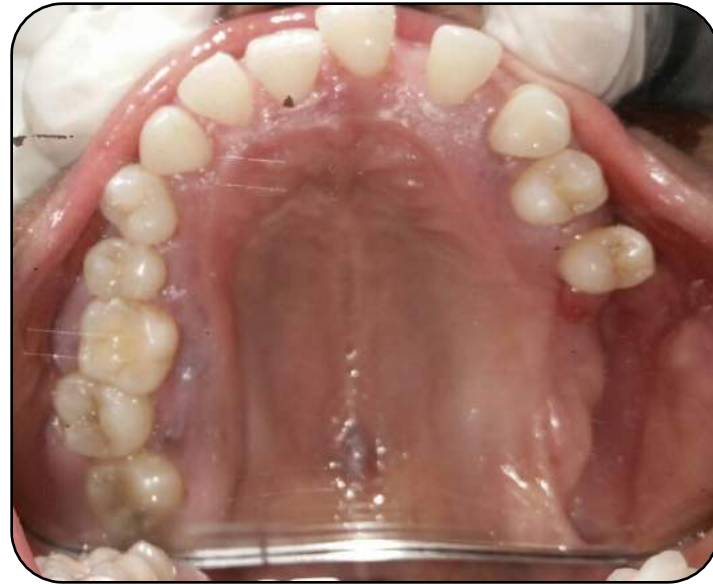

POST -OP, MAXILLARY ARCH



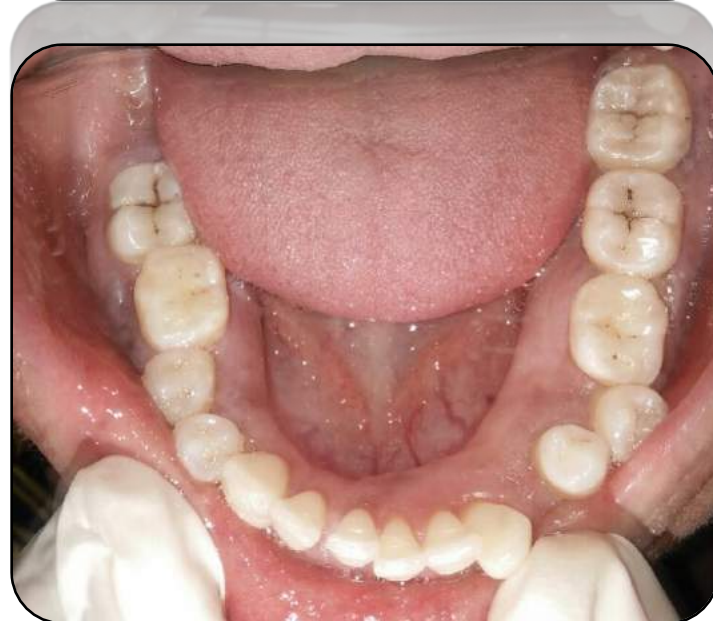

POST -OP, MANDIBULAR ARCH